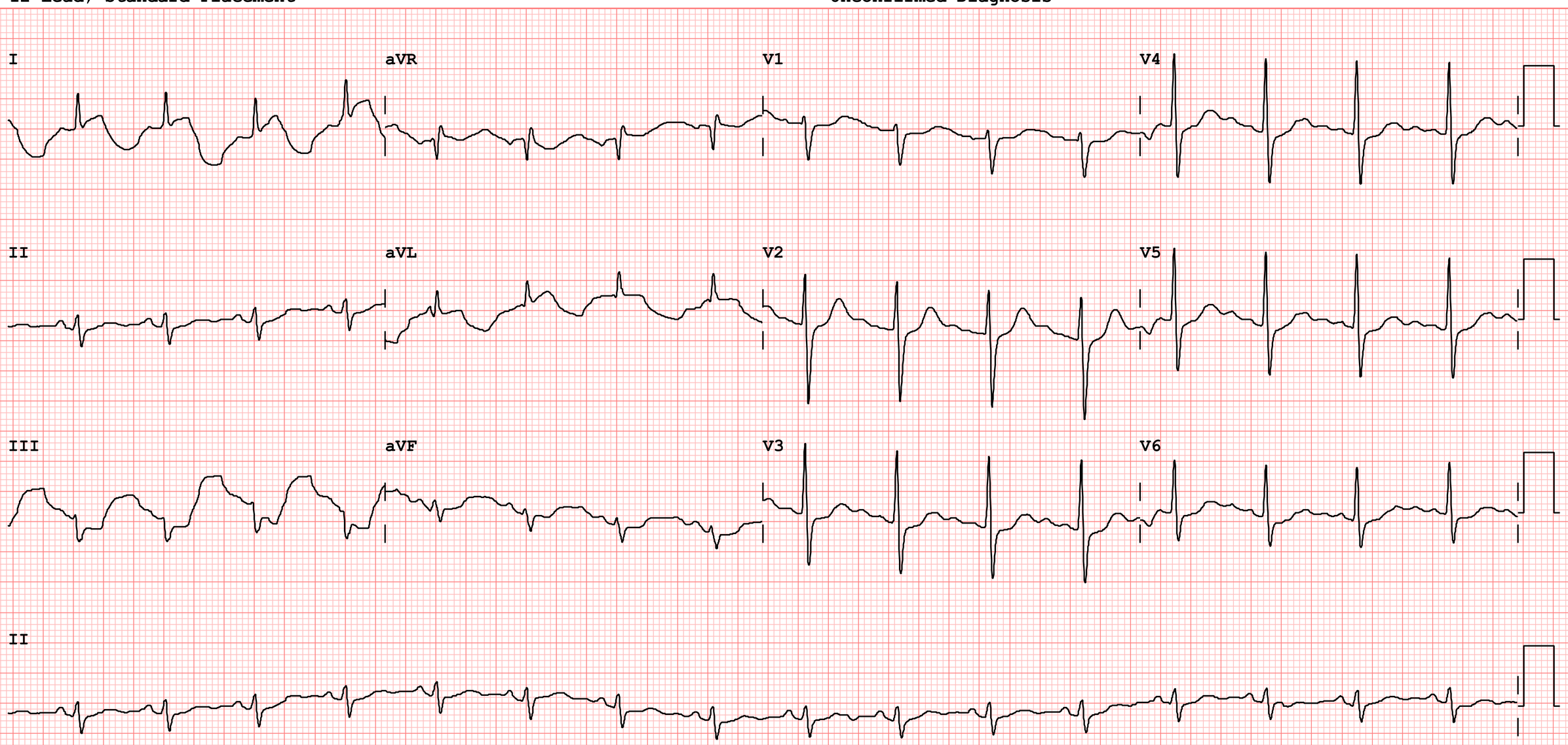
RAVULA SREE RAMREDDY 17/08/2021 10:34:13

67 Years Male SRINIVASA HEART CENTRE,HNK,WGL.

Rate	99	. SINUS RHYTHM	normal P axis, V-rate 50- 99
RR	606	. LEFT ANTERIOR FASCICULAR BLOCK	axis(240,-40), init forces inf
PR	128	. BORDERLINE LOW VOLTAGE, EXTREMITY LEADS	all extremity leads <0.6mV
QRSD	92	. NONSPECIFIC REPOL ABNORMALITY, LATERAL LEADS	ST dep, T neg, I aVL V5 V6
QT	346		
QTcB	444		
QTcF	409		
--AXIS--			
P	57		
QRS	-45		
T			

- ABNORMAL ECG -

12 Lead; Standard Placement Unconfirmed Diagnosis



Device: Speed: 25 mm/sec Limb: 10 mm/mV Chest: 10.0 mm/mV F 60~ 0.15-150 Hz 100B CL P?